MID LUMBAR - L3  
AXIAL VIEW → SUPERIOR ENDPLATE



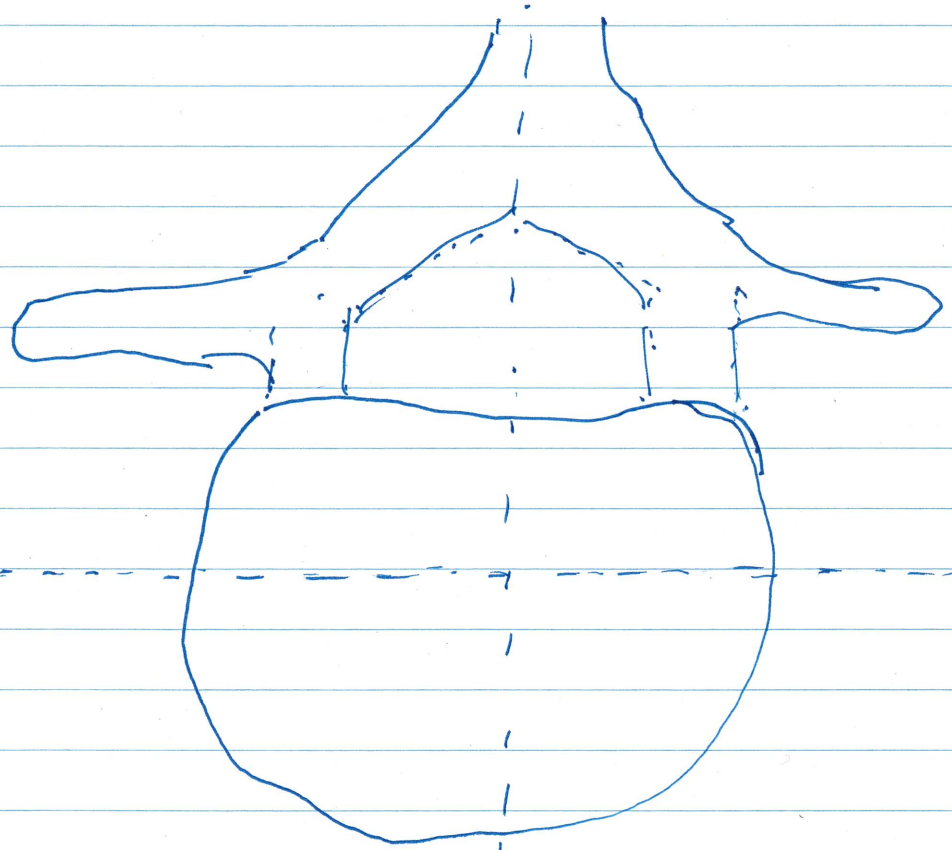

CORONAL  
PLANE  
MIDLINE  
VERTEBRA

SAGITTAL PLANE  
MIDLINE

