MID LUMBAR - L3
AXIAL VIEW → SUPERIOR ENDPLATE



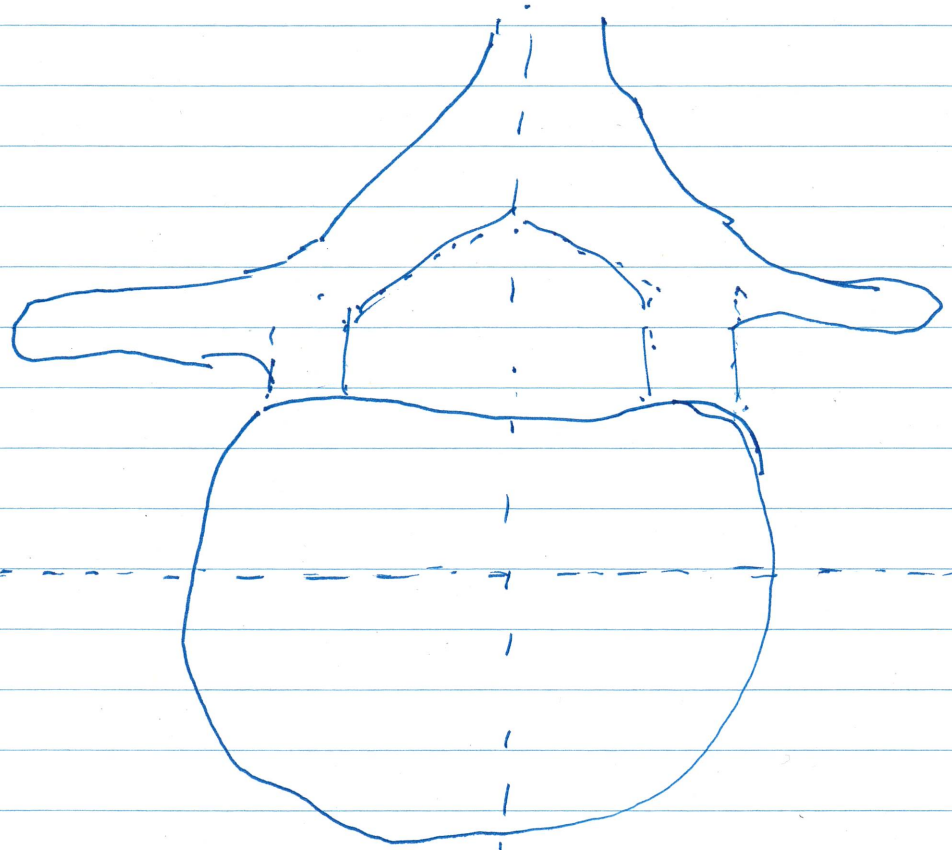

CORONAL
PLANE
MIDLINE
VERTEBRA

SAGITTAL PLANE
MIDLINE

